# All-ceramic single-tooth restorations for treating damaged dental enamel: Long-term results in patients with and without amelogenesis imperfecta

Andrea Klink, Fabian Hüttig and Martin Groten

## Introduction

Teeth that have been affected by extensive wear or a genetic disorder can be successfully restored with adhesively bonded all-ceramic restorations. The following article summarizes the outcomes of a series of complex clinical cases. Two different groups of patients require the rehabilitation of impaired full dentitions:

- 1. Patients whose teeth show extensive erosion, abrasion or attrition caused by their diet (e.g. consumption of energy drinks) and/or overuse (e.g. grinding)
- 2. Patients who have a genetic disorder that affects the tooth structure and the composition of the tooth enamel (e.g. amelogenesis imperfecta, AI) (Figures 1 to 3)

Patients in the first group usually start experiencing problems (e.g. pain and compromised esthetics) in their forties and fifties. The teeth become shorter and look yellowish; parts of the existing tooth structure become fragile and a loss of vertical dimension occurs. Patients with a genetic enamel defect generally require treatment when they are in their teens. Today's advanced all-ceramic and adhesive systems allow minimally invasive tooth preparation and they produce durable, functional and esthetic restorations.

Before treating patients with dental erosion, it is important to obtain their full medical history (e.g. bulimia nervosa or reflux disease) and find out about their eating habits. If possible their general practitioner should also be involved in the treatment. If the patient is experiencing functional problems, these should be addressed in a pretreatment phase. In patients with a congenital defect of the tooth structure, a thorough clinical and radiological examination is of utmost importance, since in addition to the enamel defects (Figures 4 and 5), these individuals may also suffer from follicular cysts, abnormal tooth eruption, retained or impacted teeth, an open bite or dental pulp calcification (Figures 6 to 8). The disorder is furthermore associated with gingival and periodontal disease. This must be taken into consideration in the preliminary treatment of hypomineralized and hypocalcified enamel. Depending on the severity of the impairment of the enamel formation, an adhesive bond may be much weaker than it would be on healthy enamel. As a result, the adhesive bond must be generated in the dentin in most cases (Figure. 9).

Correspondence address:
Dr Andrea Klink, Dr Fabian
Hüttig, PD Dr Martin Groten
Universitätsklinikum Tübingen
(Universitätsklinik für Zahn-, Mundund Kieferheilkunde / Center for
Dentistry, Oral Medicine, and
Maxillofacial Surgery)
Osianderstraße 2-8
72076 Tübingen/Germany

andrea.klink@med.uni-tuebingen.de www.medizin.uni-tuebingen.de

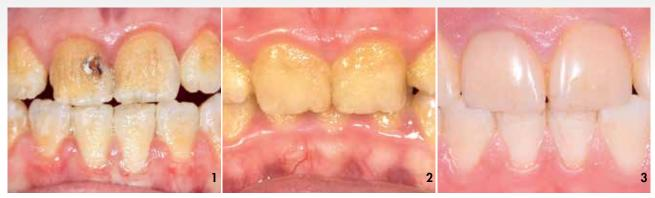

Figures 1 - 3: Three phenotypes of the autosomal dominant inherited amelogenesis imperfecta in the anterior teeth of three sisters

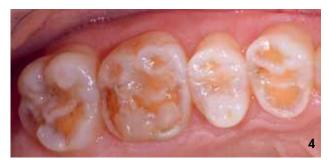

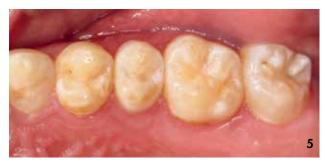

Figures 4 & 5: The posterior teeth of AI patients also show different types of enamel defects. The enamel layer may be missing entirely.

At present, no guidelines or scientific reports of an evidence-based protocol are available for the treatment of patients with Al. In a long-term study conducted at the Tübingen University Hospital, we identified the type of complications which could arise with adhesively placed all-ceramic single-tooth restorations in the mentioned patient groups.

# Data base and examinations

For our study, we selected patients who regularly attended the recall appointments and who had been treated as follows:

Single-tooth restorations (crowns, partial crowns) made of silicate (Si) or lithium disilicate ceramic (LiDi) had been placed with an adhesive composite. Table 1 contains a list

Table 1 — Overview of materials used

Group	Name	Manufacturer	Other characteristics		
Silicate ceramic	Celay (feldspathic ceramic) IPS Empress 1	Vita Zahnfabrik, Bad Säckingen, Germany Ivoclar Vivadent, Schaan, Liechtenstein			
Lithium disilicate ceramic	IPS Empress 2 IPS e.max Press	Ivoclar Vivadent, Schaan, Liechtenstein			
Veneered zirconium oxide frameworks	Ceramill Zolid Vitablocs YZ Cercon	Amann Girrbach, Pforzheim, Germany Vita Zahnfabrik, Bad Säckingen, Germany DeguDent, Hanau, Germany			

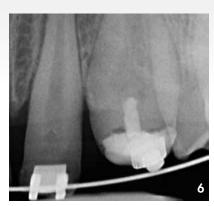

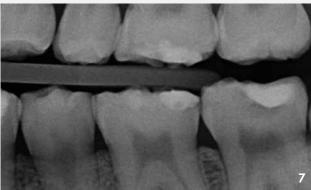

Figures 6 & 7: The entire crown of tooth 23 is missing (Fig. 6). The bitewing radiograph (Fig. 7) shows normally formed dentin: parts of it are bare, while other parts are covered with only a thin layer of enamel.

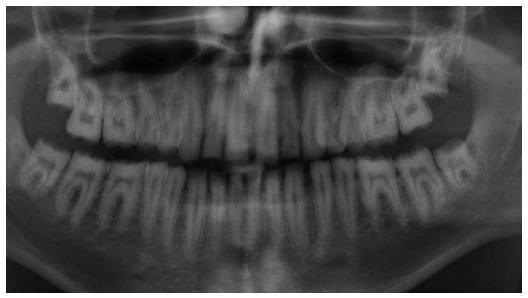

Figure 8: The panoramic radiograph shows a severe form of Al. None of the teeth show any enamel coverage.

of the materials used.

The patients had lost a maximum of four teeth. The missing teeth were replaced with not more than a three-unit all-ceramic bridge or a single-tooth implant with an all-ceramic crown. The patients whose vertical dimension of occlusal had to be opened by more than 4 mm were given an occlusal appliance which they had to wear 24/7 for at least four months before the treatment. The rapid developments in the field of all-ceramic materials continue to open up new treatment modalities. Initially, however, feldspathic and leucite-reinforced silicate ceramics were copy-milled to produce esthetic single crowns, which could be used in posterior teeth and were placed with the adhesive technique.

A clinical check-up program was initiated in order to monitor the quality of the treatment results. Therefore, the tooth status, periodontal probing depth and papillary bleeding index as well as the quality of all the restorations were annually assessed and classified according to the Ryge criteria. Irreparable fractures, tooth loss and deep probing depths were classified as "absolute failures". If the quality of a restoration was deemed to be compromised, but a new restoration was not justified, it was classified as a "relative failure" (e.g. chipping, cracking of the ceramic).

# Patients, observations and results

The study involved 17 patients between the ages of 12 and 69 (at the time of the restoration placement) and a total of

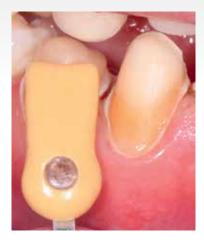

Figure 9: In many cases, the dentin colour deviates considerably from the norm. It is therefore important to select the correct tooth shade for an esthetic outcome of the monolithic crowns.

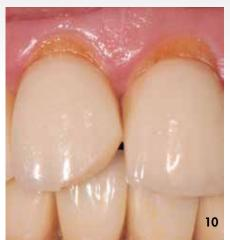

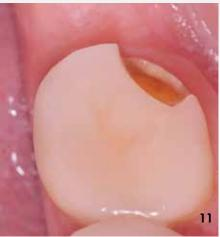

Figure 10: Grade 3 chipping of an IPS Empress II anterior crown after 16 years. The restoration was repaired by adhesively bonding the fragment in place again. Figure 11: Classical fracture of a molar crown (in this case Celay silicate ceramic, Vita Zahnfabrik) after 14 years. The crown was completely removed and a new restoration was placed after minimal preparation.

450 restorations (Table 1 – QR code). Nine of the patients suffered from some form of Al. The patients were observed over a period of maximum 17 years. During this time, the following complications occurred in 44 restorations (10 %) in 11 patients (65 %):

• Eleven of the 44 restorations were classified as "absolute failures", which translates to an overall survival rate of 99.8 % after three years and 91.4 % after ten years. No significant

differences were noted between patients with or without Al.

• Thirty-three of the "relative failures" were caused by chipping (25). It is interesting to note that 11 of the "chipoffs" were recorded in one patient alone. Despite the observed complications, the success rate was 95.7% after three years and 81.4% after ten years. A statistically relevant difference was noted between patients with and without Al. The success rate of patients with Al was significantly higher.

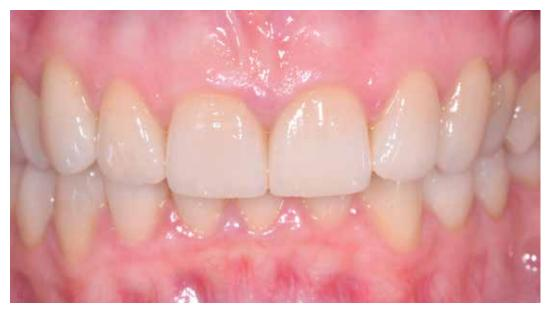

Figure 12: Photo of the restorations placed in the patient shown in Figure 2 after five years of service.

Table 2 — Overview of all restorations placed, their observation period and material groups, assigned to the respective patient.

Pat#(Al?)	Age at the time of treatment	Observation period (months)	Crowns Lithium disilicate ceramic	Silicate ceramics	Partial crowns Lithium disilicate ceramic	Bridges	Total number of restorations
1 (AI)	12-13	171	6	22	0	0	28
2	41	182	0	27	<u> </u>	0	27
3	60	88	0	22	<u> </u>	1	23
4 (AI)	17	101	28	0	0	0	28
5 (AI)	39	98	28	0	0	0	28
6	31	26	28	0	0	0	28
7 (AI)	18	81	24	0	0	o	24
8	69	72	17	9	11	<sub>0</sub>	28
9 (AI)	18	65	27	0	0	<sub>0</sub>	27
10	65	61	20	0	4	1	25
11 (AI)	48	59	24	0	0	0	24
12 (AI)	23	51	27	0	0	0	27
13	43	50	27	0	0	0	27
14	45	43	20	0	0	2	22
15	26	41	28	0	0	0	28
16 (AI)	20	36	28	0	0	0	28
17 (AI)	17	23	27+1*	0	0	0	28
N= 8							
(without AI)	Ø 47.5 y.	Ø 70 months	141	49	15	4	208
N=9 (without AI)	Ø 23.6 y.	Ø 76 months	219	22	0	0	242

<sup>\*:</sup> Single-tooth crown (lithium disilicate ceramic), adhesively cemented on an implant abutment Al: Amelogenesis Imperfecta

# **Discussion**

The long-term performance of the different materials shown in Table 1 and 2 (QR code on page 7) was assessed on the basis of adhesively bonded single-tooth restorations. During an observation period of ten years, we found that fractures of single-tooth silicate ceramic restorations were spread over the entire length of time (Figures 10 and 11), whereas lithium disilicate crown failures tended to occur towards the end of it. These results are comparable to those in the literature. Nevertheless, it must be noted that even though the number

of restorations involved in our study was high, the number of patients was relatively low. Consequently, our findings are limited in terms of their validity. However, they do allow us to identify certain trends.

Molar restorations fractured most frequently: after about five years of service and primarily in patients whose vertical dimension had not been opened. The type of material used may have been responsible for the fractures or the restorations may have been too thin. We were surprised by the fact that the patients with Al had fewer complications

than the patients without AI. We had assumed that their restorations would not perform as well due to the "unfavourable" conditions for the adhesive bond. Age may have played a role in this finding, since the patients with AI were about 24 years younger on average compared with the other subjects. In addition, the results of the AI patients showed that adhesive all-ceramic restorations do not cause any endodontic problems. Therefore, they can be classified as a long-term treatment option. Nonetheless, the teeth of patients with AI require circumferential preparation to prevent any weak areas such as cement lines and to restore the function and anatomy of the teeth.

# **Summary**

Adhesively cemented all-ceramic single-tooth restorations achieve excellent clinical results irrespective of the initial situation (Figure. 12). However, patients with a history of functional problems are expected to have a higher rate

of technical complications. Overall, it is likely that about two in one hundred crowns every year will show some sort of complication after five to ten years of service and that primarily restorations in molars will fracture. Therefore, we recommend at least one check-up per year in order to treat any complications as early as possible and therefore minimize the risk of failure.

## **Annotation**

The present results were previously published in the following article: Klink A, Groten M, Huettig F; Complete rehabilitation of compromised full dentitions with adhesively bonded all-ceramic single-tooth restorations: Long-term outcome in patients with and without amelogenesis imperfecta. J Dent. 2018 Mar;70:51-58. doi: 10.1016/j.jdent.2017.12.011. Epub 2017 Dec 21.

Reprinted with permission by Reflect 01/2020